

caput  
cervicis  
thoracis  
lumbalis



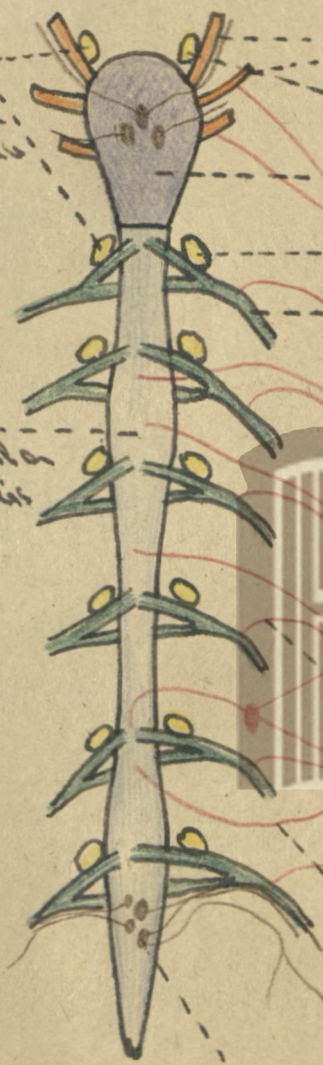

caput  
cervicis  
thoracis  
lumbalis

Medulla  
spinalis

caput  
cervicis  
thoracis  
lumbalis

caput  
cervicis  
thoracis  
lumbalis

caput  
cervicis  
thoracis  
lumbalis

caput  
cervicis  
thoracis  
lumbalis

caput  
cervicis  
thoracis  
lumbalis